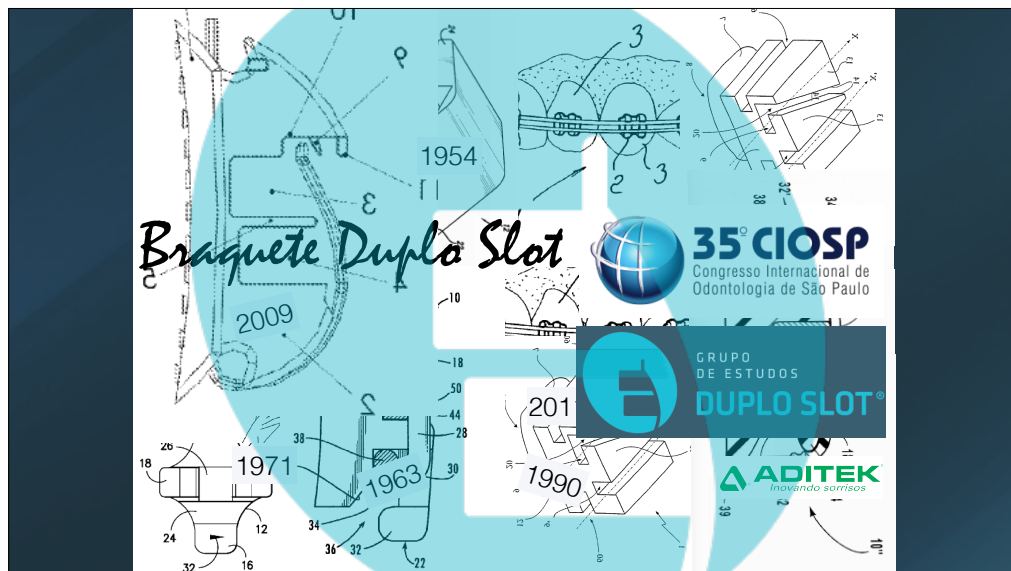




Porque utilizar Braquetes Autoligados?

Qual Braquete Autoligado utilizar?



Quando utilizar Braquetes Autoligados?

Braquete Autoligado passivo ou interativo?

Braquete Autoligado



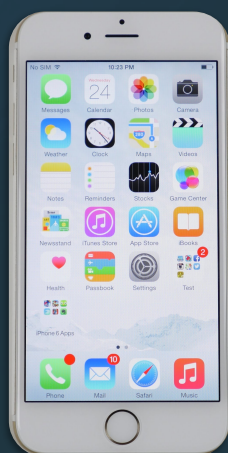

Braquete Autoligado





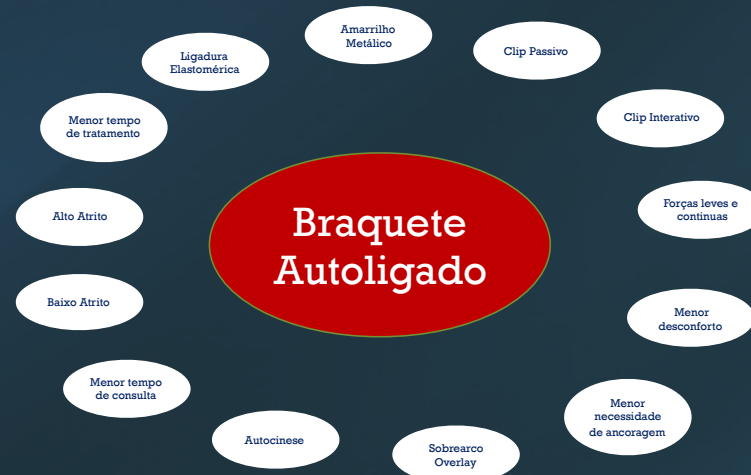

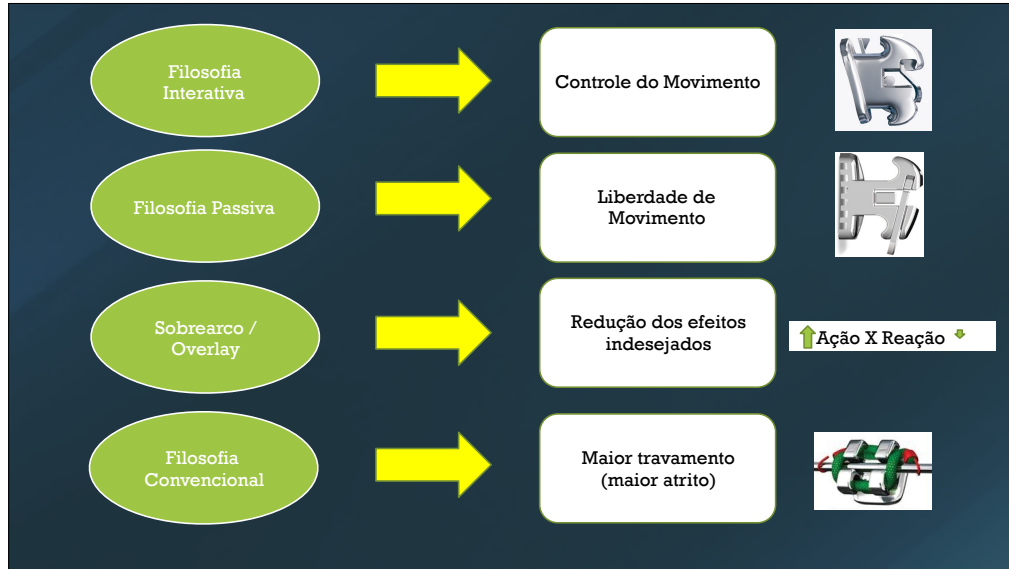

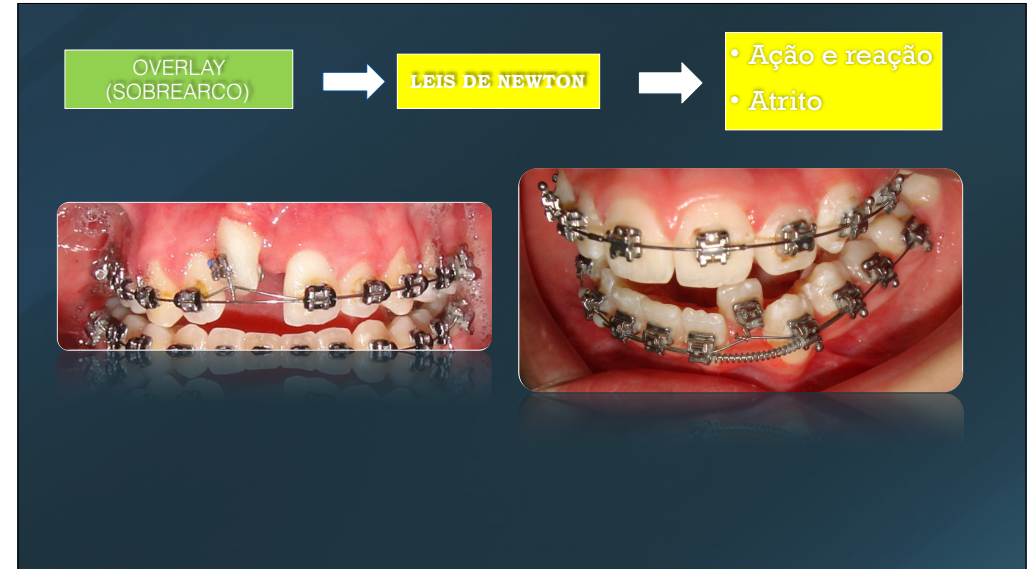

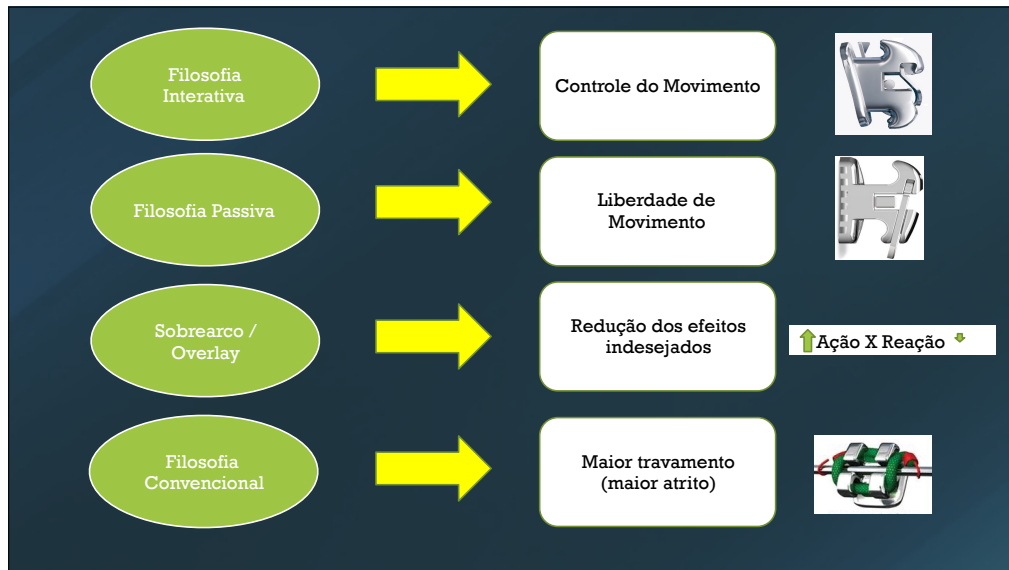

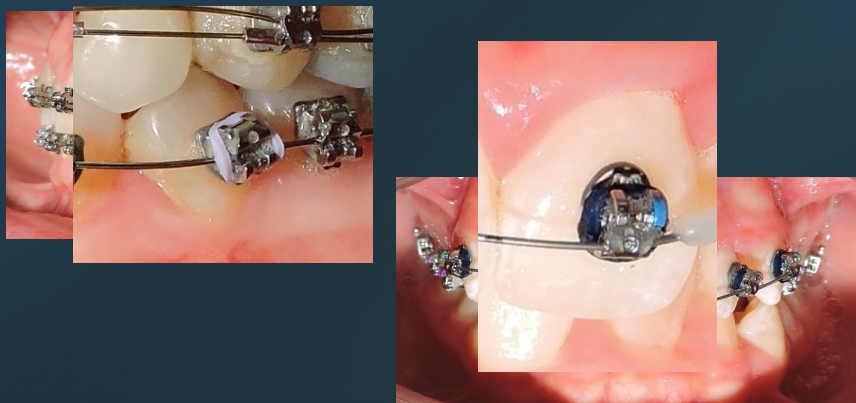

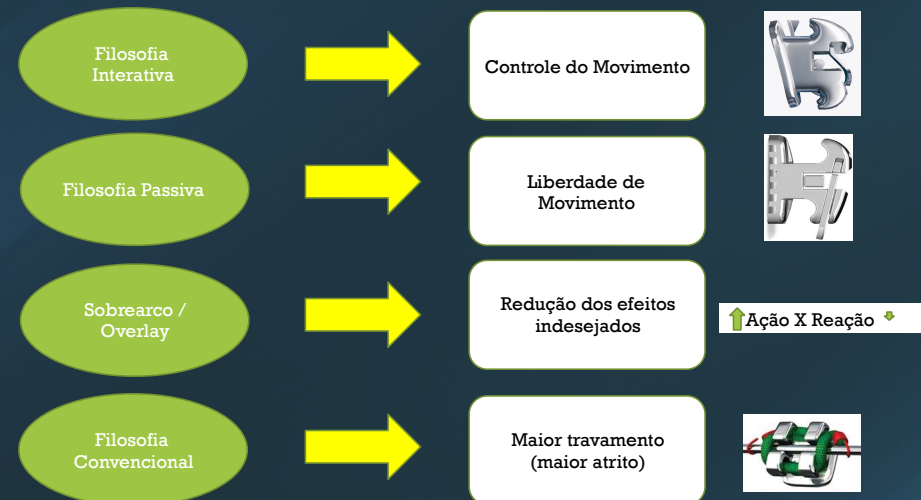

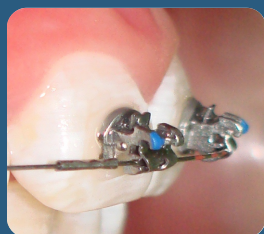

BioClipPI
Duplo Slot

2009

Prof. Chune Avruch Janovich
Porto Alegre-RS



Prof. Temístocles Uriarte Zucchi
Erechim- RS

2009-2014



©

I

SLOT INTERATIVO
 .018 X .028
 OU
 .022 X .028

SLOT PASSIVO
 0.20 x .028

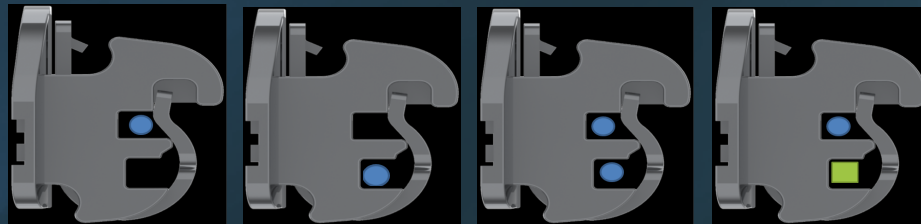

Simplificar e Facilitar

Grupo DS representado por:



Prof. Chune Avrukh Janovich
Porto - Alegre - RS - BR



Prof. Temístocles Uriarte Zucchi
Erechim - RS - BR



Prof. Thaer Hamid
Venância Aires- RS- BR



Dr. Rafael Soligo
Erechim- RS - BR

chune@duploslot.com.br
zucchi@duploslot.com.br
thaerhamid@duploslot.com.br
rafaelsoligo@duploslot.com.br



Prof. Temístocles Uriarte Zucchi
Erechim - RS - BR



Simplificando a Ortodontia com
Braquete Autoligado Duplo Slot

zucchi@duploslot.com.br



Simplificando a Ortodontia com
Braquete Autoligado Duplo Slot



Caso 1 **INTRUSÃO**

Nome: C.S
Idade: 38 anos

Ancoragem

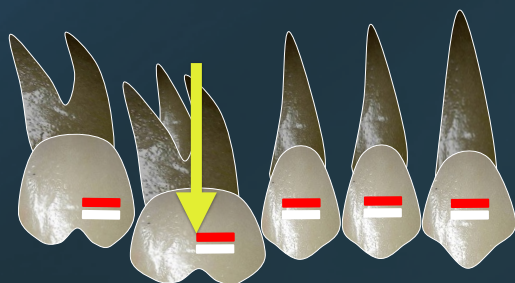

Ancoragem



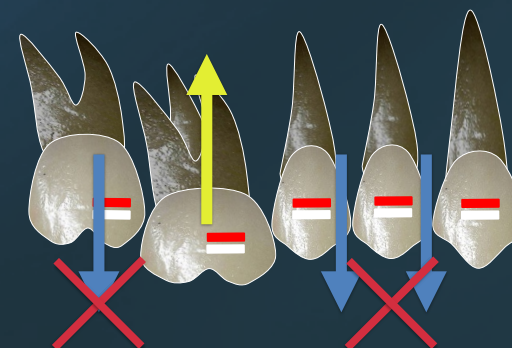

Espaço para intrusão

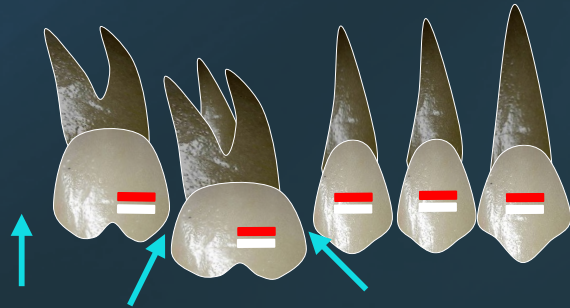

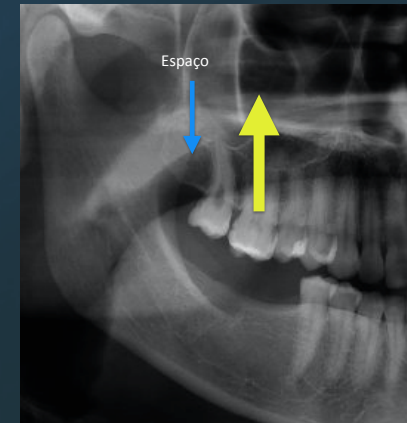

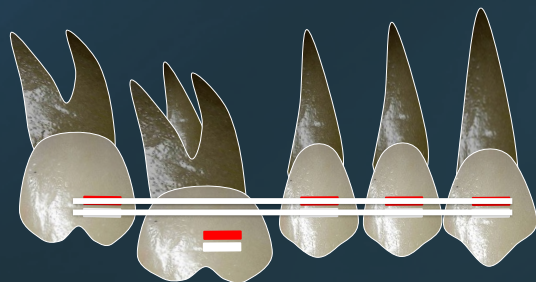

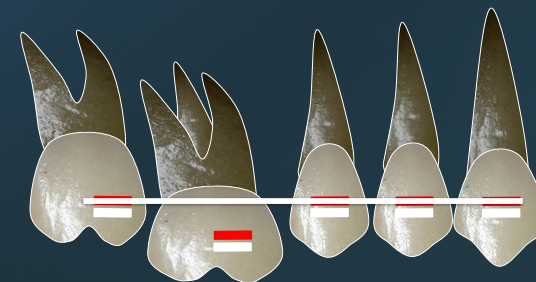

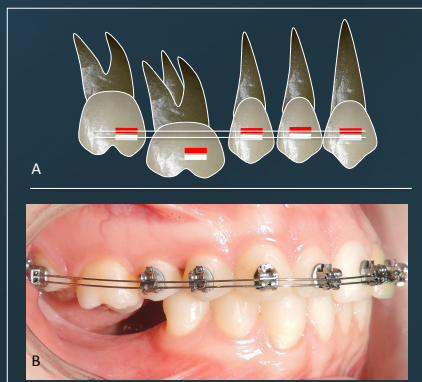

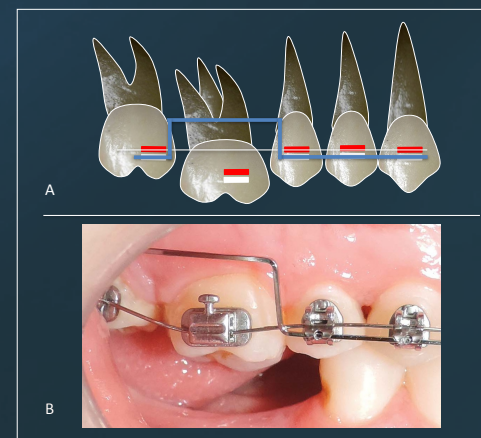

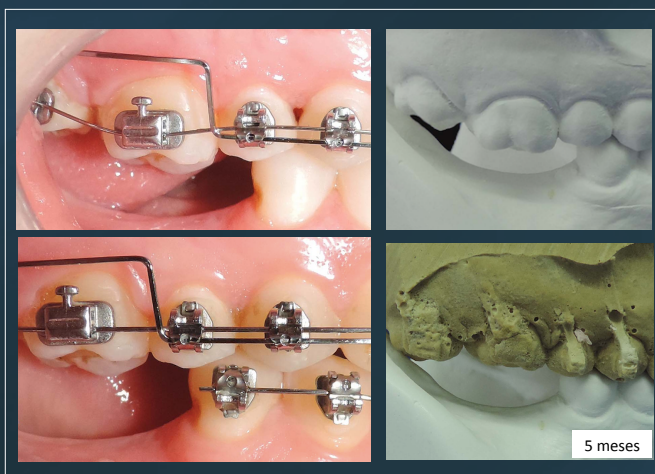

Caso 2 **Mordida Aberta Dentária**

Nome: J.D
Idade: 18 anos





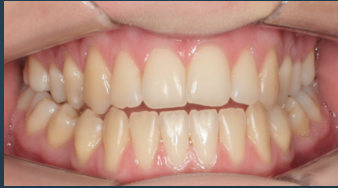

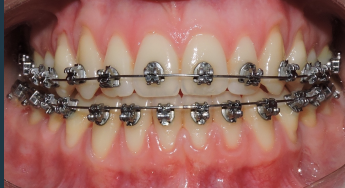

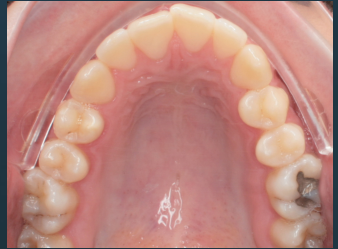

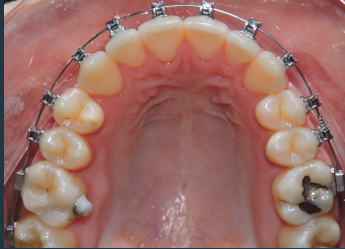

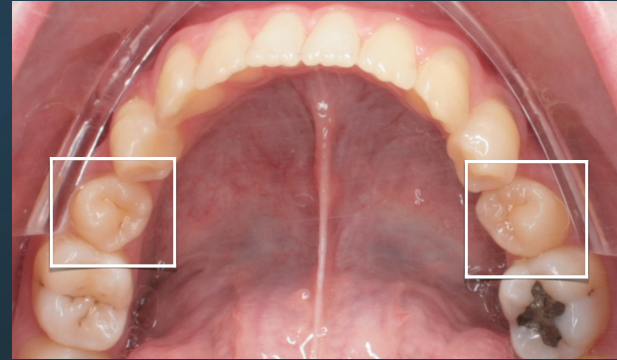

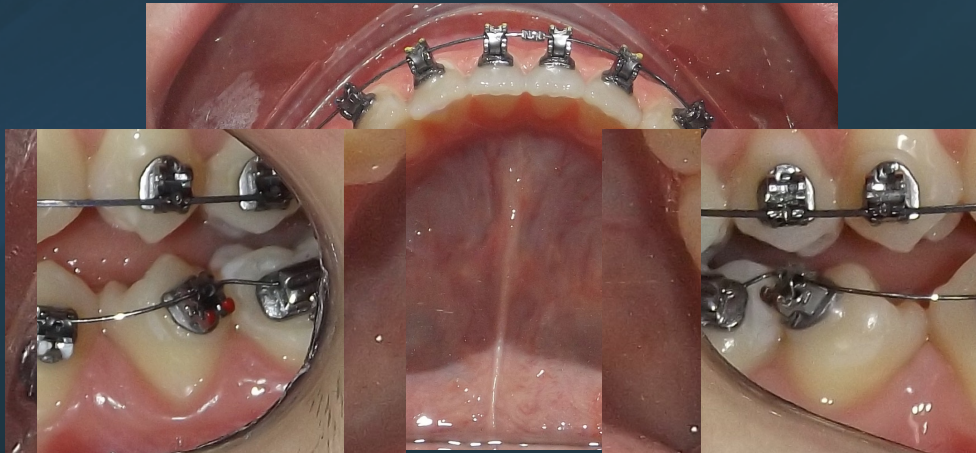

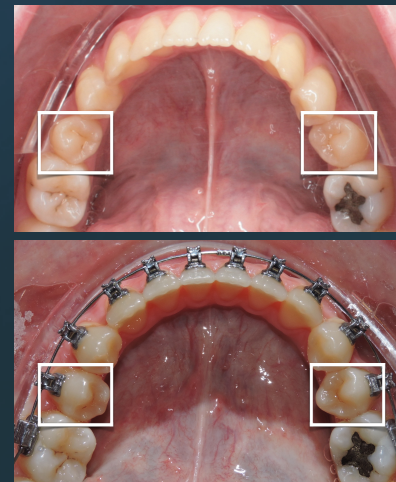

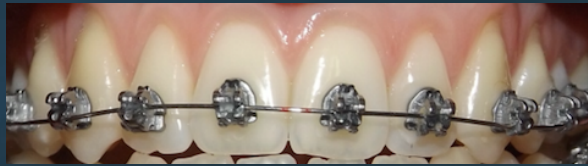

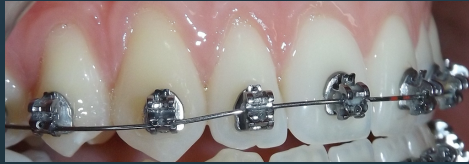

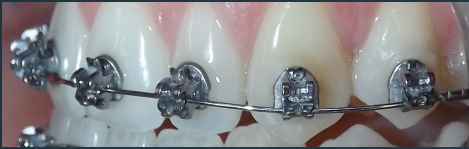

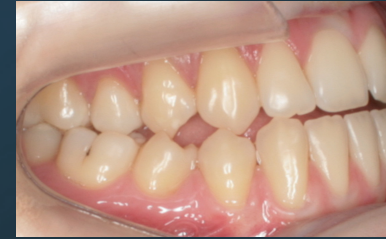

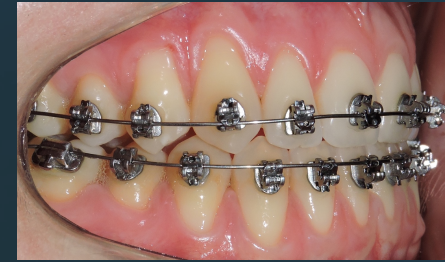

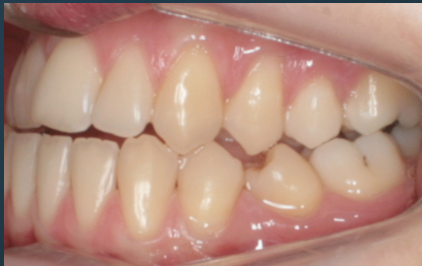

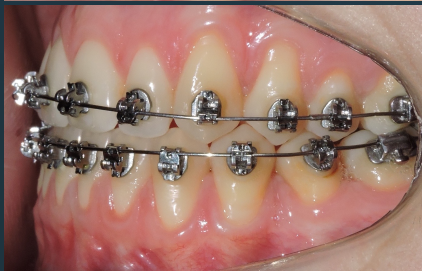

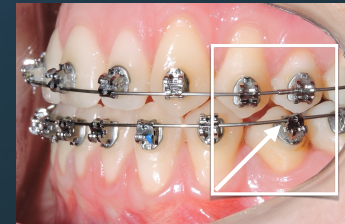

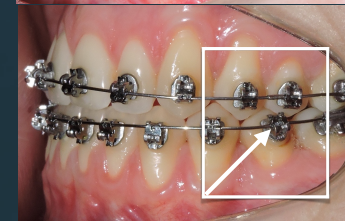

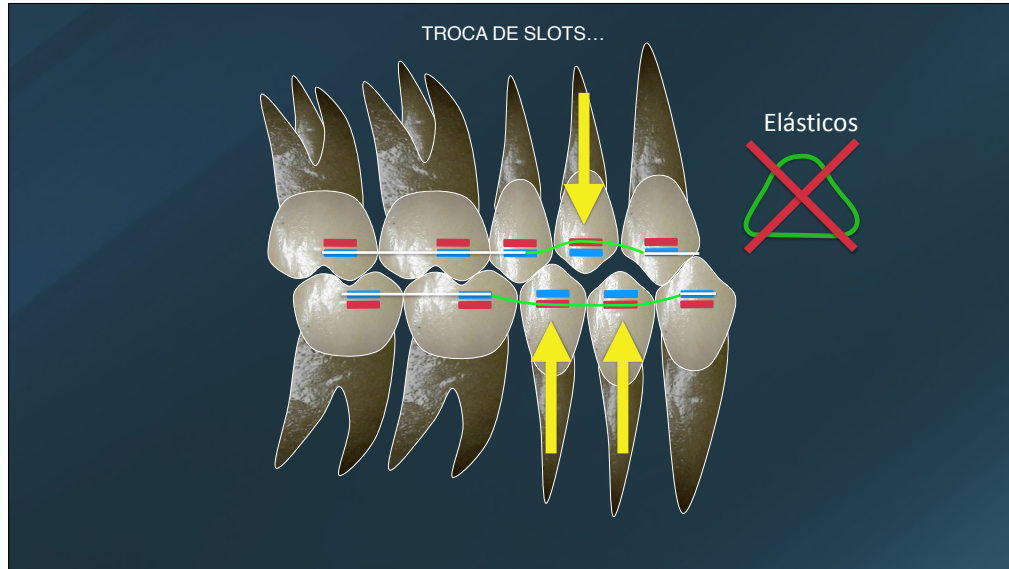

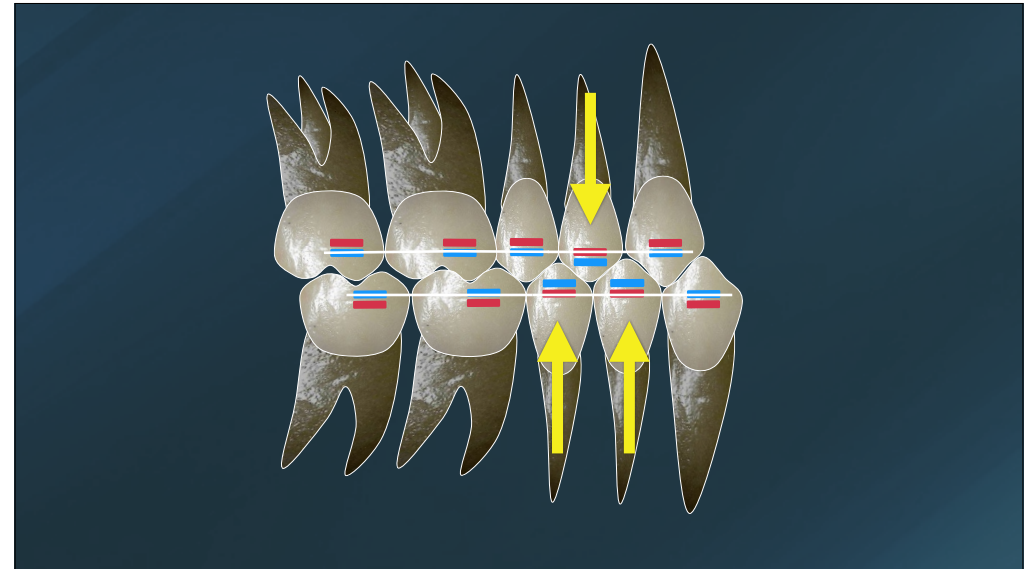

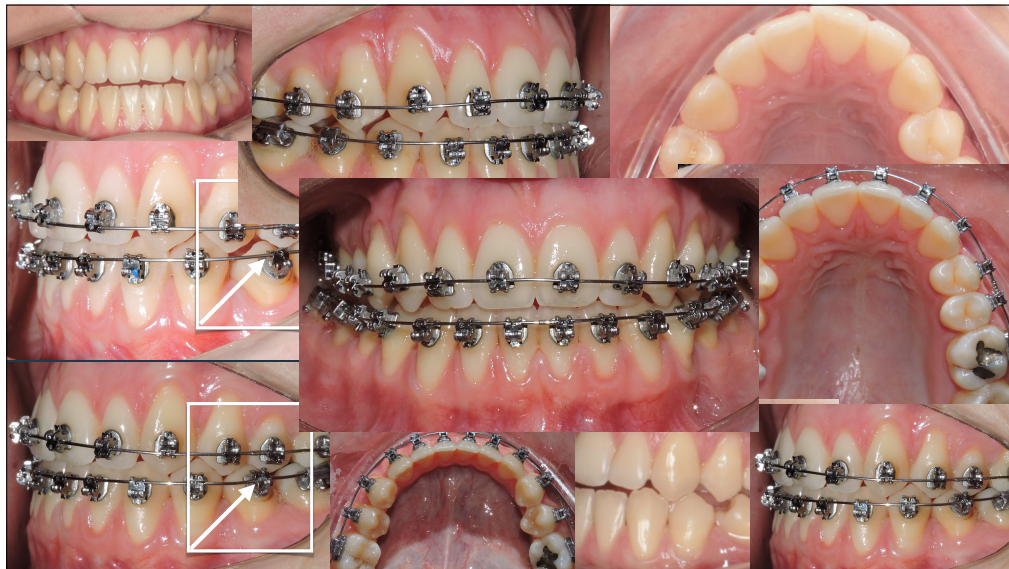

35° CIOSP
Congresso Internacional de
Odontologia de São Paulo

Caso 3

INTRUSÃO

Nome: M.S
Idade: 26 anos



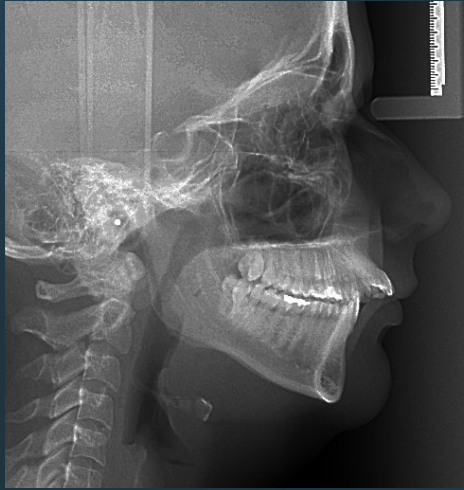

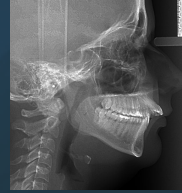

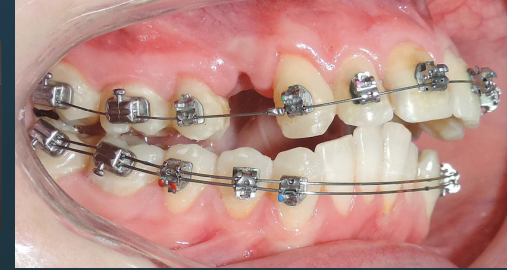

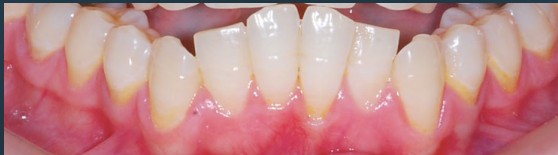

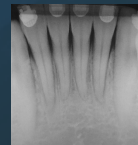

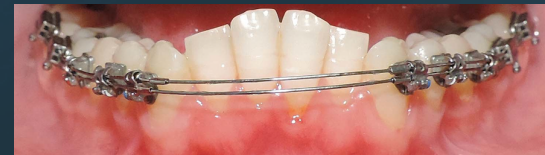

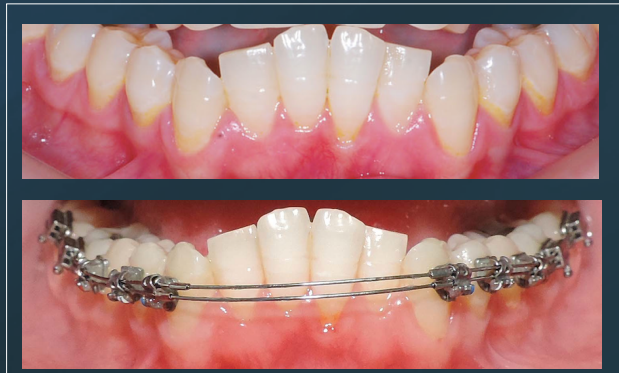

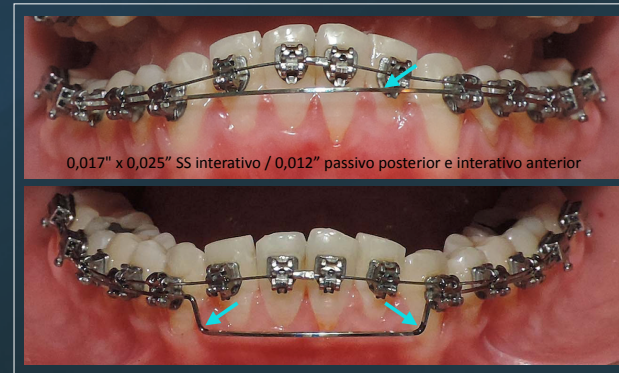

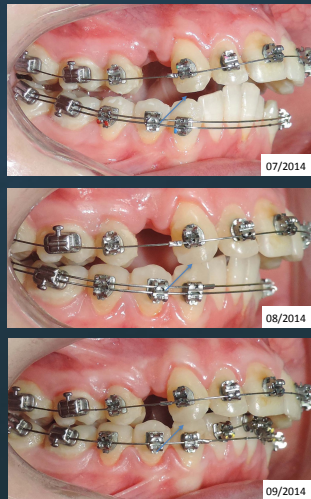

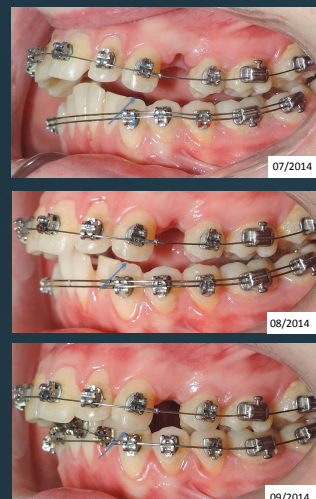

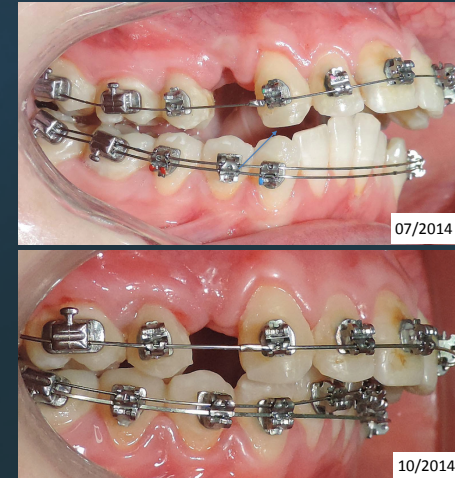

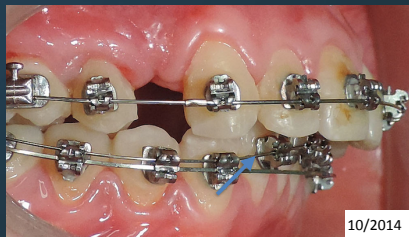

10/2014



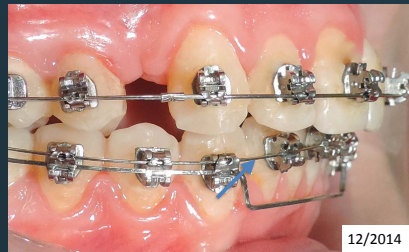

12/2014



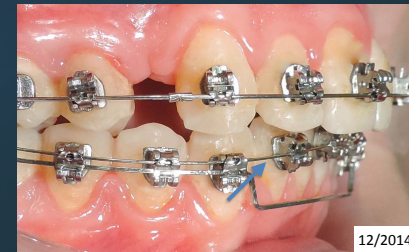

12/2014



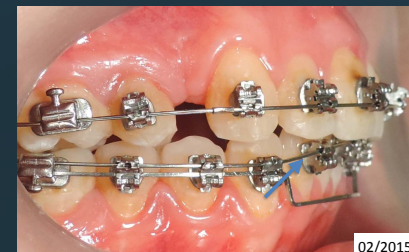

02/2015



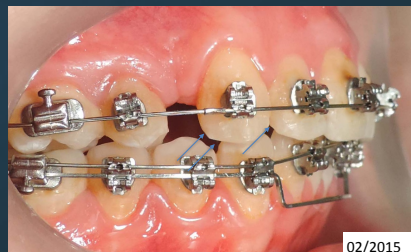

02/2015



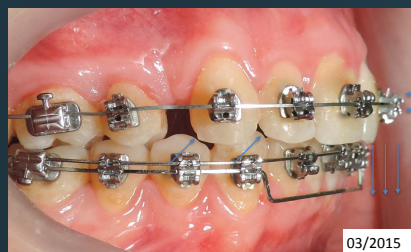

03/2015

Intrusão
anterior inferior
potencializou
autocinese,
melhorando o
encaixe do
canino.

FIO 0,016X22" termo colocado mês 03/15



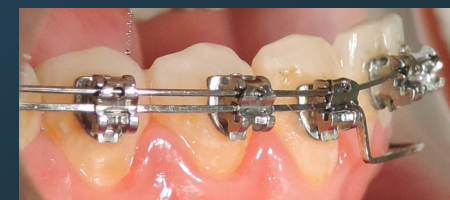

02-15



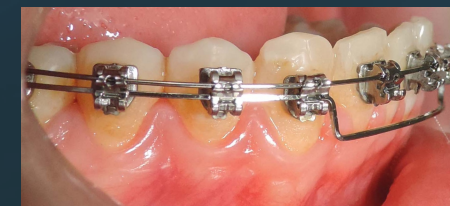

03-15



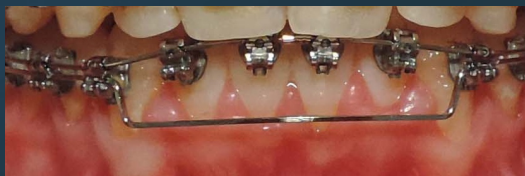

02-15



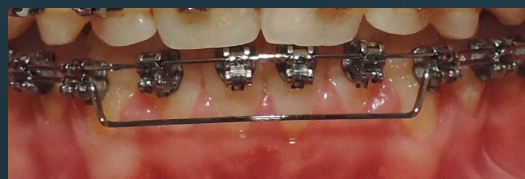

03-15

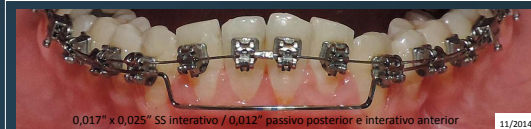

0,017" x 0,025" SS interativo / 0,012" passivo posterior e interativo anterior

11/2014



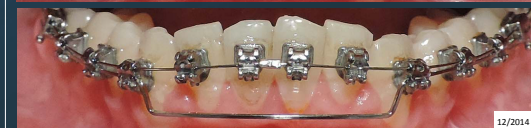

12/2014



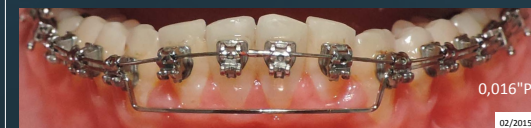

0,016"P

02/2015

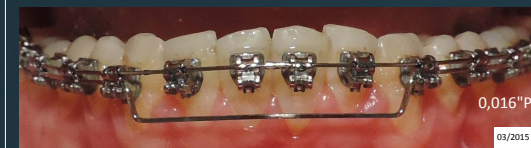

0,016"P

03/2015



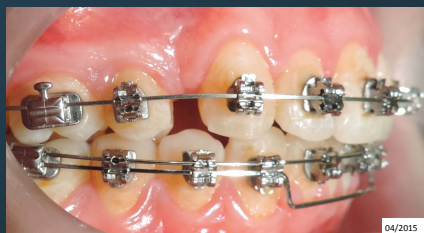

04/2015



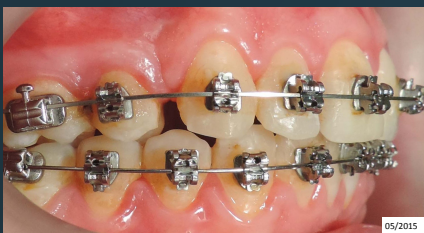

05/2015



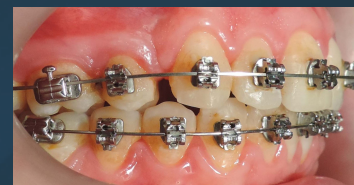

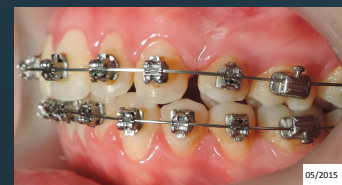

05/2015

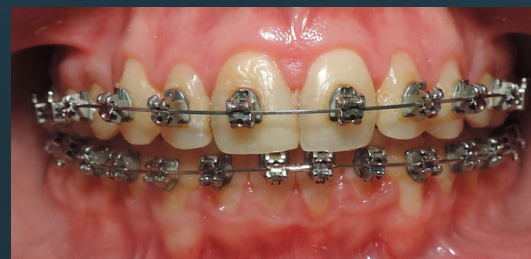

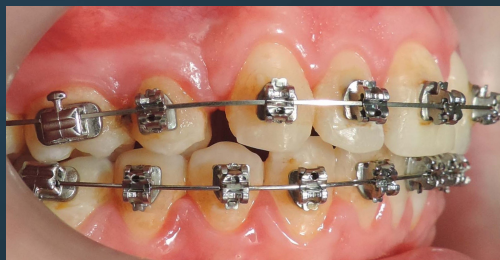

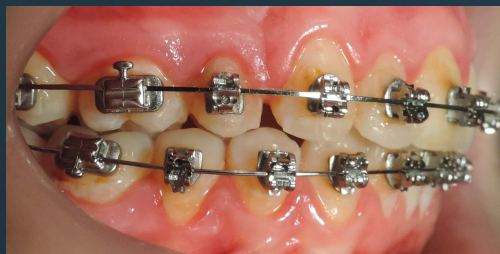

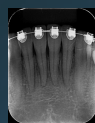

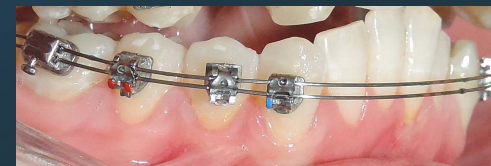

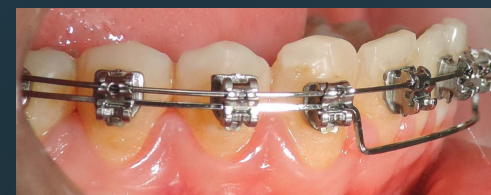

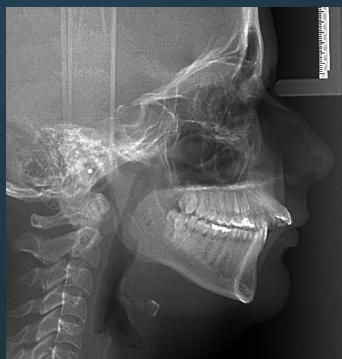

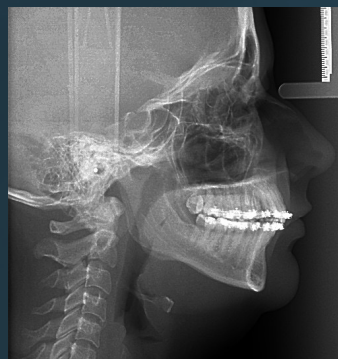

MECÂNICAS



A
B
C
D
E
F
G
H
I
J
K
L
...



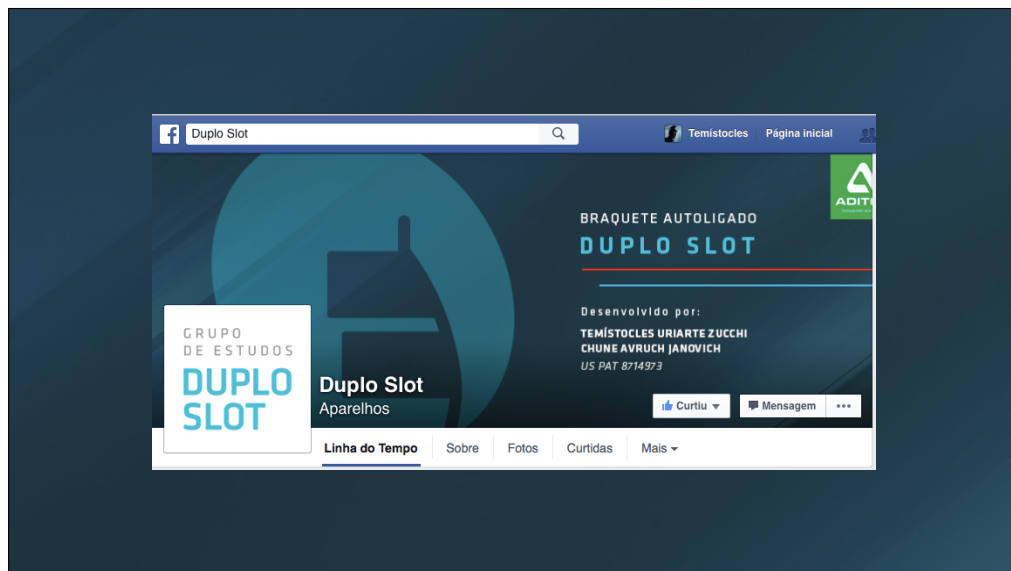

Obrigado pela Atenção

